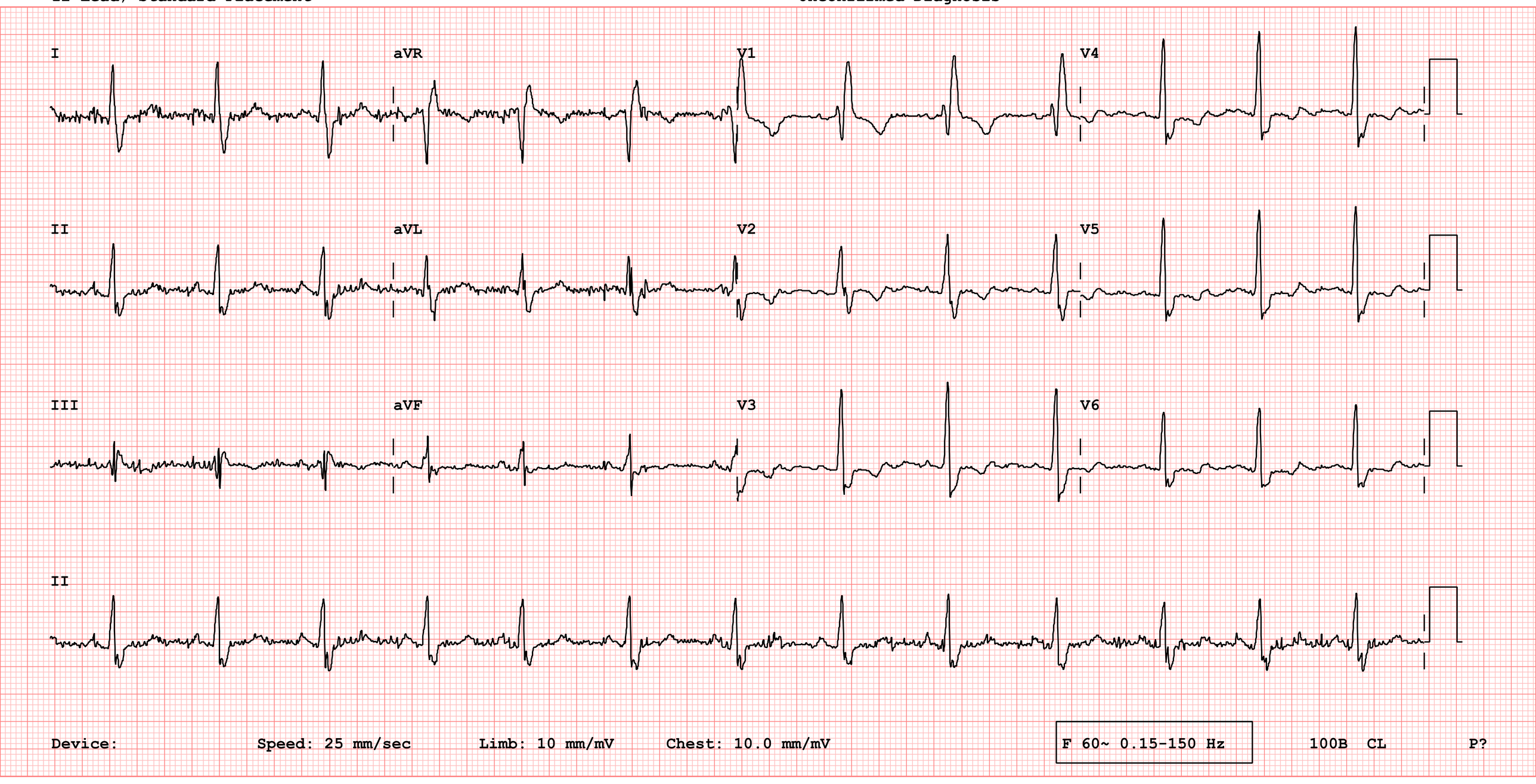
TAYYABUNNISA 23/08/2024 19:40:57

54 Years Female SRINIVASA HEART CENTRE,HNK,WGL.

Rate	80	. SINUS RHYTHM	.....normal P axis, V-rate 50- 99
RR	750	. RIGHT BUNDLE BRANCH BLOCK	.....QRSd>120, terminal axis(90,270)
PR	145	. NONSPECIFIC T ABNORMALITIES, LATERAL LEADS	.....T <-0.10mV, I aVL V5 V6
QRSD	139		
QT	430		
QTcB	497		
QTcF	473		
--AXIS--			
P	40		
QRS	27		
T	12		

- ABNORMAL ECG -

12 Lead; Standard Placement Unconfirmed Diagnosis



Device: Speed: 25 mm/sec Limb: 10 mm/mV Chest: 10.0 mm/mV F 60~ 0.15-150 Hz 100B CL P?